Spiny dogfish *Squalus acanthias*

1. Lateral line
2. Rostrum
3. Eye
4. Spiracle
5. Nares
6. Mouth
7. Gill slits
8. Internal gills
9. Ampullae of Lorenzini
10. Pectoral fin
11. Pelvic fin
12. Dorsal fin
13. Anal fin
14. Caudal fin
15. Male claspers
16. Cloaca
17. Liver
18. Gall bladder
19. Stomach
20. Ovary
21. Pericardium
22. Ventricle
23. Atrium
24. Conus arteriosus
25. Sinus venosus



Sabrina Cornish and Carol Wenzel. 2019



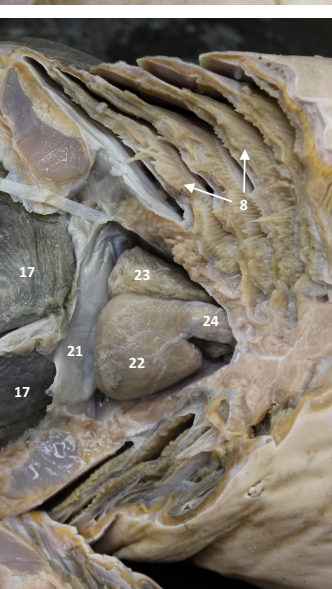

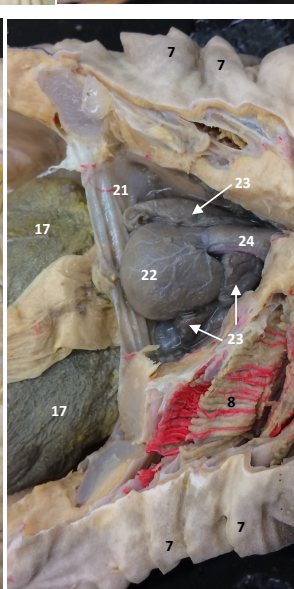

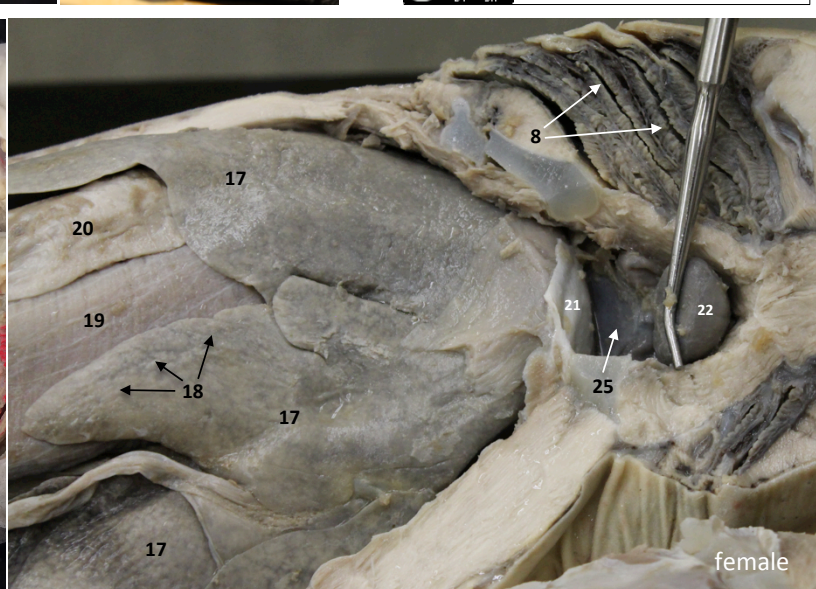

Spiny dogfish

Squalus acanthias

