Bony Fish

Class Osteichthyes



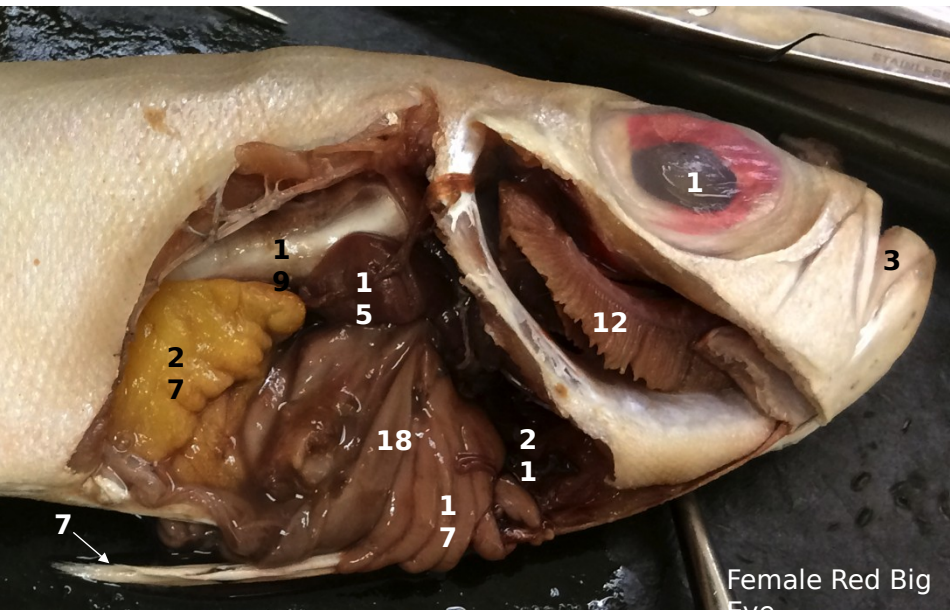

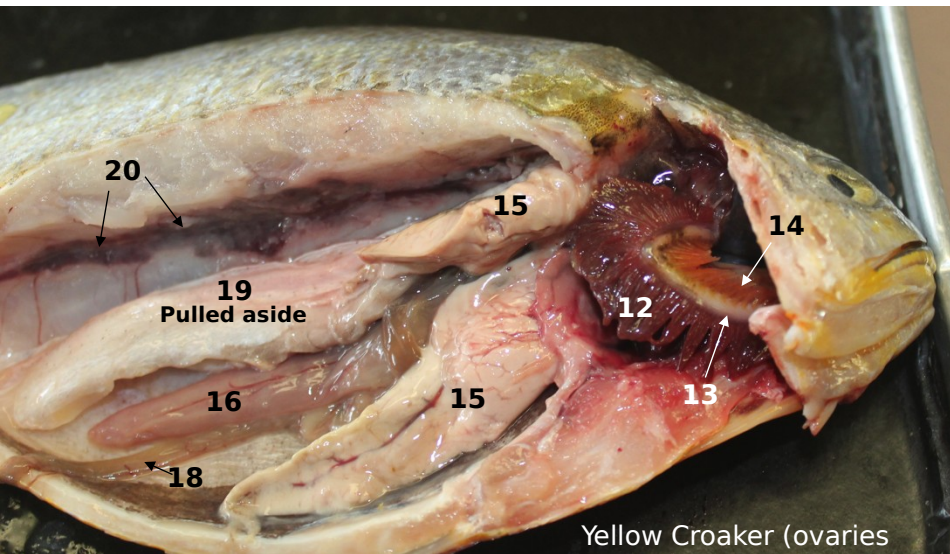

CC BY SA Cornish and Carol Wenzel. 2019



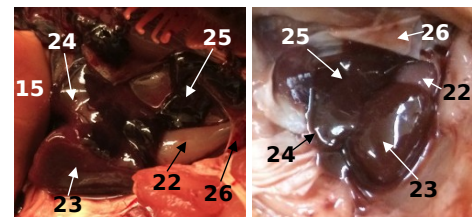

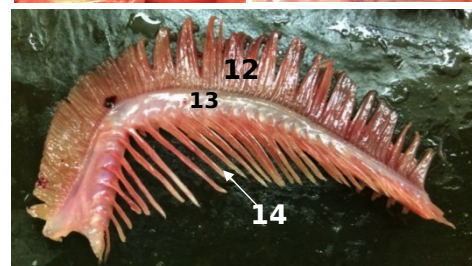

Bony Fish

Class Osteichthyes

1. Operculum
2. Pelvic fin
3. Anal fin
4. Caudal fin
5. Gill filaments
6. Gill arch
7. Gill rakers
8. Liver
9. Stomach
10. Pyloric ceca
11. Intestine
12. Swim/air bladder
13. Kidney
14. Heart
15. Spleen
16. Ovary
17. Egg
18. Testis

